FIGURE 1

FULL SPINAL COLOUM



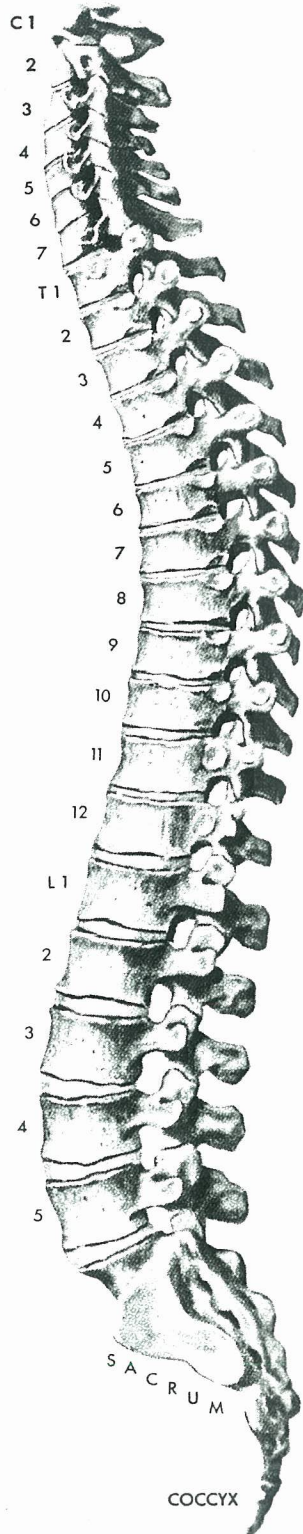

**SPINAL CORD
COVERED AND
PROTECTED BY
SPINOUS PROCESS**

**CERVICAL
VERTEBRAE**



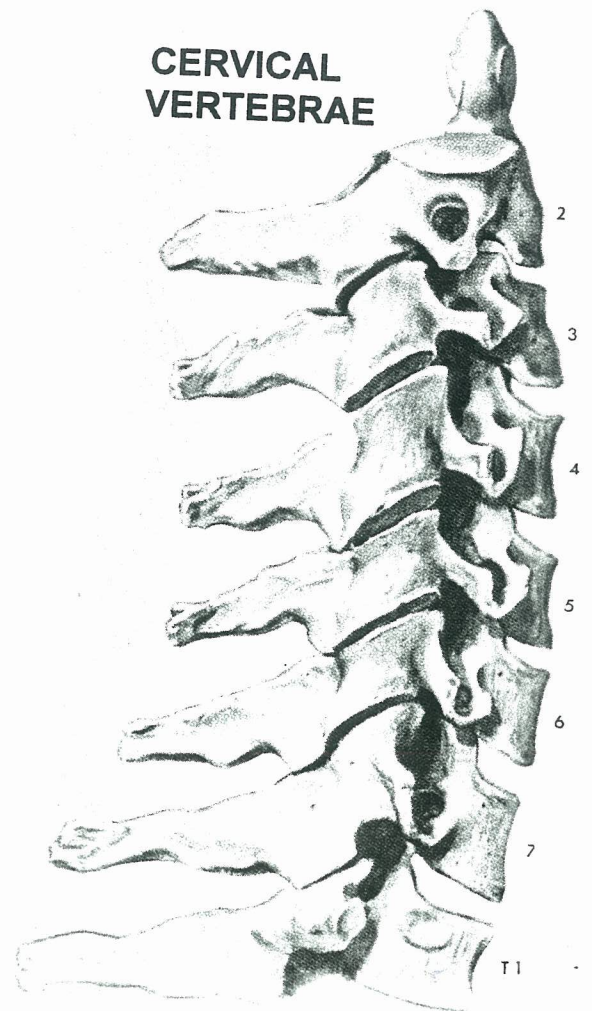

Lumbar Spine and Spinal Cord (diagram)

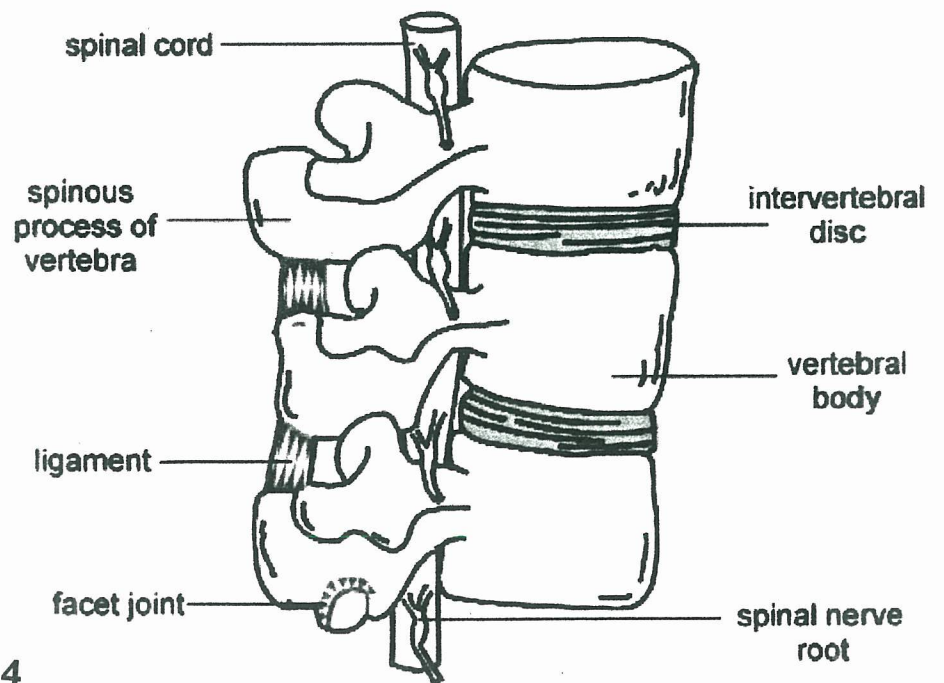

FIGURE 2

**THE REPAIR SET UP WITH
SPINAL CORD SHOWN ONLY**

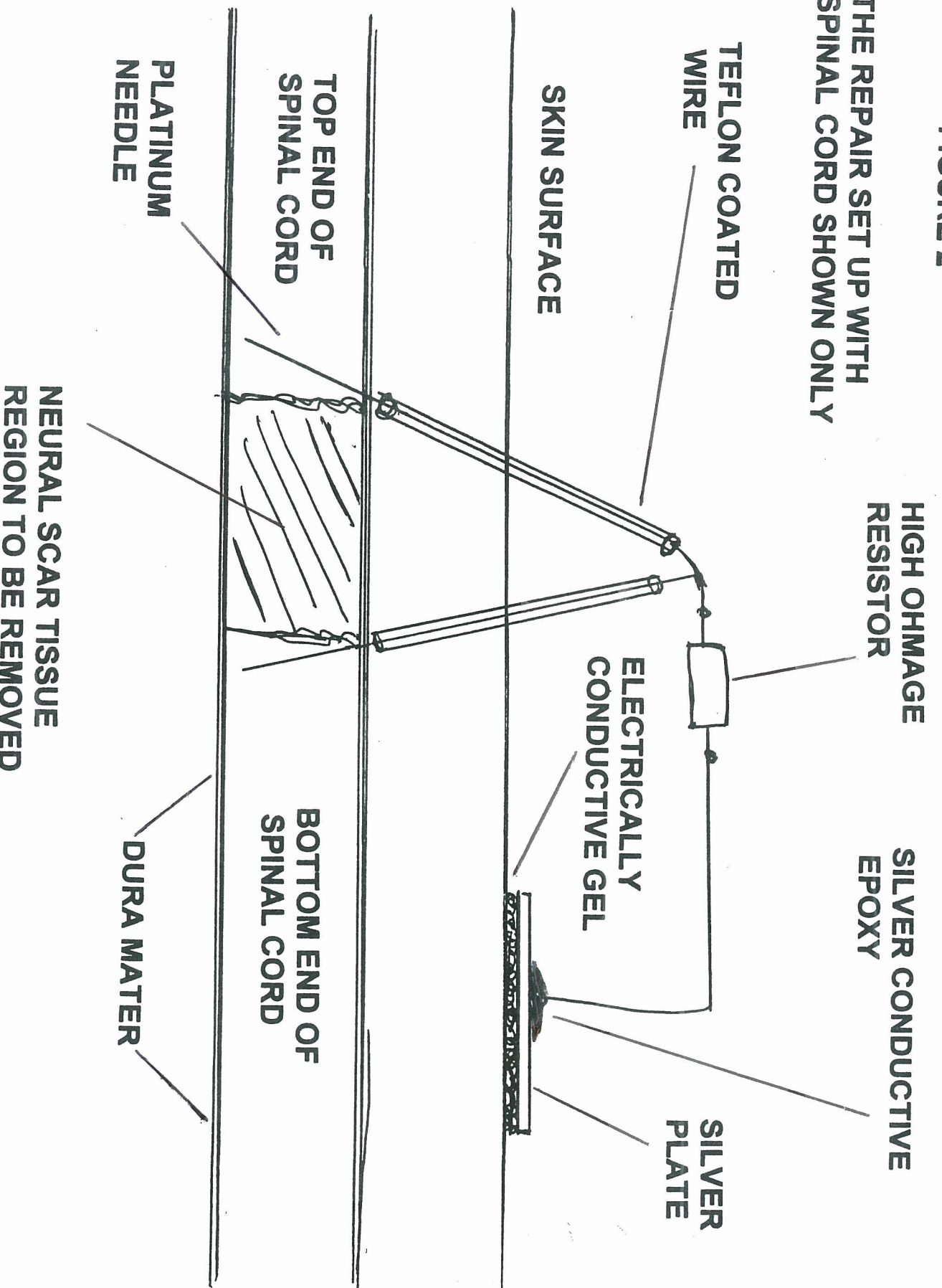

FIGURE 3

